

CAUSELESS HAPPINESS ORGANISATION-REGISTRATION FORM

SPONERSHIP FORM FOR FINANCIAL ASSISTANCE FOR MEDICAL TREATMENT

PATIENT REG NO : CHO/585/

DATE : 25 JUN 2019

BENEFICIARY DEMOGRAPHY

PATIENT'S NAME :PARI PASWAN

DATE OF BIRTH : 24 OCT 2015

RELIGION : HINDU

GENDER :MALE ☐ FEMALE ☒ TRANSGENDER ☐



PATIENT'S & FAMILY DETAIL (IN MIN 30 WORDS)

Little Pari is suffering from deadly disease of Eye cancer. She is the only child of Mr Rajesh Kumar Paswan (Father) & Mrs. Sanju Paswan (Mother). Mr. Rajesh, is the eldest son in the family he is taking care of his old parents and two younger sisters through his earnings. Pari has lost her right eye due to cancer and need proper treatment for her cancer infected left eye. Please support this little child.

GUARDIAN 'S DETAIL :

FATHER'S NAME: MR. Rajesh Kumar Paswan

MOTHER'S NAME : Mrs. Sanju Paswan

AGE : 32YRS

AGE : 29YRS

OCCUPATION : FARMER

OCCUPATION : HOUSEWIFE

SIBLING : BROTHER ☐ SISTER ☐ TRANSGENDER ☐

FAMILY INCOME: Rs. 6000-7000 MONTHLY

TREATMENT DETAILS:

PATIENT SUFFERING FROM : EYE CANCER (RETINOBLASTOMA)

TREATMENT PRESCRIBED : CHEMOTHERAPY & EYE OPERATION

APPROXIMATE EXPENSE FOR WHICH FINANCIAL ASSISTANCE REQUIRED:

COST OF TREATMENT : Rs.1,53,000 (Approx)

PARENT CONTRIBUTION :NIL

TOTAL AMOUNT FUND REQUIRED : Rs.1,53,000 (Approx)

TREATMENT IS DONE AT : AIIMS

DECLARATION:

I HEREBY DECLARE THAT THE INFORMATION GIVEN ABOVE IS TRUE AND TO THE BEST OF MY KNOWLEDGE.I AM NOT IN THE FINANCIAL POSTION TO ARRANGE FUNDS REQUIRED FOR THE TREATMENT OF MY CHILD.I AM FULLY AWARE OF THE FACT THE ORGANISATION WILL BE RAISING FUND FOR THE TREATMENT OF MY CHILD AND I HAVE NO OBJECTION WITH IT.

(SIGN OF THE FATHER/GUARDIAN)



सेना में

श्री मान ट्रिस्ट महीदय

काजलेस इन्प्रीनेस ऑर्गनाइजेशन

महीदय,

सावित्र्य निवेदन है कि मेरा नाम राजेश पासवान

हूँ और मैं किसानों का काम करता हूँ मेरा

मासिक आय ६००० से ७००० रूपया है।

मेरी बेटी का नाम पति पासवान है और उम्र ३ साल - ४ माह है।
जिसका - आरंभ के सर - है।

मेरी बेटी का बलात्कृत - समल हॉस्पिटल में चल रहा है।

डॉक्टर ने बच्ची का बलात्कृत के लिए - १,५३,००० रूपया का

उत्तरदायी है।

जिसके लिए मैं असमर्थ हूँ मेरी बेटी का अपमान करना
जारी है बलात्कृत - मेरी बेटी कि एक और अपमान का के -
निकाल दि गई है - और दूसरी और के लिए - जल्द से
होना जारी - है।

इसलिए मेरा निवेदन है कि मेरी बेटी के बलात्कृत के लिए
आर्थिक सहायता प्रदान करने की कृपा करें।

मेरे इस सत्या का संदेह आजादी रहेगा -

दा-याबाद

राजेश पासवान

पता: गाँव अवथदी

पो. पो. अवथदी

१. जिला गाँवपुरा

राज्य - उत्तर प्रदेश

For
CACAUSE

Pichabh Singh
TRUSTEE



तार का पता- "मेडिनिस्ट"
TELEGRAM - "MEDINST"

दूरभाष : २६५८८५००, २६५८८७००, २६५८६६००

Telephones : 26588500, 26588700, 26589900



अखिल भारतीय आयुर्विज्ञान संस्थान
ALL INDIA INSTITUTE OF MEDICAL SCIENCES
अन्सारी नगर, नई दिल्ली-११००२६ (भारत)
ANSARI NAGAR, NEW DELHI - 110029

संदर्भ सं / Ref. No.....

दिनांक / Date

**ESTIMATE CERTIFICATE
TO WHOM IT MAY CONCERN**

This is to certify that Shri/Ms. Pari Age 3 yrs Gender F

S/o, D/o, W/o Rajesh Kumar is getting treatment under Dr. Rakesh Meel (Unit II) Dept.

Wide registration no. 20160050114688 UHID No. 102199064

is suffering from BL Retinoblastoma (LE - group D)

He/She has been advised for Medicine/Surgery/Surgical items/procedure/package and the approximate

Cost of the total treatment is amount to Rs 1,53,000/-

(in words) Rupees one lakh fifty-three thousand only

Item-wise break-up of expenditure of the estimate (if applicable) is as below.

Cost in Rs.

1.	Inj. omnipaque 200ml	Rs. 3000
2.	Inj. Nimodipine	Rs. 3000
3.	Inj. Melphalan	Rs. 6000
4.	Inj. Topotecan	Rs. 8000
5.	Inj. Carboplatin	Rs. 4000
6.	Miraj	Rs. 36,000
7.	Marathan	Rs. 60,000
8.	Chaperon - Rs. 30,000	
9.	Pmoline - Rs. 600	
10.	Percutaneous arterial sheath	Rs. 3000

TOTAL COST: Rs. 1,53,000/-

This Estimate certificate is being issued to avail financial assistance for treatment only.

The said estimate certificate is valid and applicable for avail financial assistance from Rastriya Arogya Nidhi (RAN), Delhi Arogya Nidhi (DAN), State Illness assistance fund, Prime Minister's Relief Fund, Health Minister's Discretionary Fund (HMDF), MP local area development fund, CM relief fund, and fund from other sources.

This Estimate Certificate is also applicable for Govt./PSU's employees and beneficiaries of ESI

The Cheaque is to be issued in favor of "Director AIIMS, New Delhi".

(Name & Signature of Consultant with Stamp)

Assistant Professor of Ophthalmology

Dr. R. P. Centre for Ophthalmic Sciences

Dr. R. P. Centre for Ophthalmic Sciences

ALL INDIA INSTITUTE OF MEDICAL SCIENCES
DR. RAJENDRA PRASAD CENTRE FOR OPHTHALMIC SCIENCES

Dated: 7/5/19

आरोग्य मित्र,

आयुषमान भारत किओस्के, (प्रधानमन्त्री योजना के अंतर्गत)
राजकुमारी अमृत कौर ओ.पी.डी. प्रतीक्षा हॉल के सामने,
गेट न.-1 के पास,

Please check the eligibility under Ayushman Bharat -PMJAY Scheme for the patient,

Patient's Name:

Pasi

UHID No.:

102199064

Domicile State:

U.P.

Urgent
Ration Card
U.P.

Medical Social Service Officer

[Signature]
7/5/19 3:20 p.m.
प्रतिष्ठा/समान सेवा अधिकारी
Medical Social Service Officer
डॉ. राजेन्द्र प्रसाद केंद्र चिकित्सा विज्ञान
Dr. R.P. Centre for Ophthalmic Sciences
आर.पी.सी. / A.I.I.M.S., New Delhi-29

PMAM on duty Please Mention:-

Eligible/Not Eligible: *Not Eligible* Time and Date *7/5/19 3:15 PM*

If Eligible, process for Golden Card.....(NO).....

Time and Date.....*7/5/19 3:15 PM*.....

Any Remarks

.....
.....

[Signature]
Name & Signature of the PMAM/PCM

राजेश कुमार

ई-डिस्ट्रिक्ट के अन्तर्गत जारी..



उत्तर प्रदेश शासन

कार्यालय तहसीलदार द्वारा प्रदत्त आय प्रमाण पत्र

जिला गाजीपुर
तहसील मोहम्मदाबाद
आवेदन क्र० 16650010265818
प्रमाणपत्र क्र० 654161060932

जारी दिनांक: 01/10/2016

यथा विभागीय (क्षेत्रीय भूलेख निरीक्षक तथा लेखपाल की) जांच/रिपोर्ट के आधार पर प्रमाणित किया जाता है कि

पुत्र/पुत्री

माता का नाम

मकान नम्बर

मोहल्ला

ग्राम

तहसील

जनपद

श्री राजेश कुमार

श्री गुप्तेश्वर कुमार

श्रीमती तारामुनी देवी

अवधही

अवधही बसन्त

मोहम्मदाबाद

गाजीपुर



उत्तर प्रदेश का/की निवासी है व उसका वर्तमान पता मकान नम्बर ग्राम अवधही बसन्त मोहल्ला अवधही तहसील मोहम्मदाबाद, जनपद गाजीपुर उत्तर प्रदेश है। आवेदक के पिता की मासिक आय अंकों में रु 2500 व शब्दों में रु. Two Thousand Five Hundred है। जिसके अनुसार कुल वार्षिक आय रु. 30000 व शब्दों में रु. Thirty Thousand है। आय का स्रोत मजदूरी है। यह प्रमाण पत्र जारी होने की दिनांक से तीन वर्ष तक मान्य रहेगा।



जारी कर्ता 

पद: 

स्थान: 

दिनांक: 

हस्ताक्षर एवं महर

BRIJ
MOHAN

Digitally Signed by
BRIJ MOHAN
O=REVENUE,
OU=REVENUE,
C=IN,CN=BRIJ
MOHAN, S=Uttar
Pradesh

सक्षम अधिकारी/तहसीलदार

डिजिटल हस्ताक्षरित
मोहम्मदाबाद, गाजीपुर
दिनांक: 01/10/2016

यह प्रमाण पत्र इलेक्ट्रॉनिक डिजिटल सिस्टम द्वारा तैयार किया गया है तथा डिजिटल सिग्नेचर से हस्ताक्षरित है। सम्बन्धित केन्द्र के अधिकृत कर्मों द्वारा प्रमाणित किया गया है। यह प्रमाण पत्र वेबसाइट <http://edistrict.up.nic.in> पर इसका पहले आवेदन क्र० फिर प्रमाणपत्र क्र० अंकित कर, सत्यापित किया जा सकता है।



NABH ACCREDITED DIAGNOSTIC CENTER

J-16, Hauz Khas Enclave, Main Aurobindo Marg, New Delhi - 110016

Phone No. : 011-49515253 - (30 Lines), Email : drgulatiimaging@gmail.com

Website : www.drgulatiimaging.in

PATIENT'S NAME: PARI	AGE/SEX: 3/F
REF. BY: A I I M S	REG. ID: PAI2093
CONTRAST USED : YES	EXAM. DATE:03-MAY-2019

MR imaging of ORBITS AND BRAIN was performed in sagittal, parasagittal, coronal and axial plane using dedicated synergy head coil on 3.0 Tesla MRI. SE, TSE, SPIR and FLAIR sequences were used to obtain FATSAT, T1 and T2 weighted images. Flow compensation techniques were employed to reduce flow artifacts. **Post contrast scans were obtained after giving I/V Gd-DTPA. (1 ml of gadolinium was administered I.V.). No immediate contrast adverse reaction was noted.**

ORBITS

Right orbital implant is seen in position.

There is evidence of retinal detachment with subretinal collection which is hyperintense to vitreous on T2W and FLAIR images on left side. A relatively defined endophytic lesion (8.3 x 4 mm) is seen along the medial wall of eye globe which is hypointense on T2W images and shows blooming on FFE images. Mild post contrast enhancement is seen.

Orbital bony margins are normal. Bilateral retro bulbar compartment is normal. Bilateral extra ocular muscles appear normal. Left optic nerve and visualized part of right optic nerve appears normal in integrity and signal intensity.

Optic chiasm appears normal.

BRAIN

The brain parenchyma appears normal in the supratentorial compartment. There is no mass effect or midline shift.

Brain stem and bilateral cerebellar hemispheres appear normal.

The lateral, third and fourth ventricles appear normal. Cortical sulci and bilateral sylvian fissures are normal.

CSF shows normal signal. There is no compression at the CV junction.

IMPRESSION: CEMRI findings reveal partially calcified endophytic lesion along medial aspect of left eye globe with retinal detachment and subretinal hemorrhage.

- Orbital implant is seen in position on right side.
- No evidence of extraocular or intracranial extension of disease noted. *Please correlate clinically.*

DR. PARVEEN GULATI, M.D
DMC. 3339


DR. ARIF MIRZA
DMRD, DNB, FRCR
Sr. Consultant (DMC. 42391)



Dr. Rajendra Prasad Centre For Ophthalmic Sciences
ALL INDIA INSTITUTE OF MEDICAL SCIENCES (AIIMS), New Delhi, 110029

Discharge Report
PROVISIONAL DISCHARGE CERTIFICATE

UHID : 102199064
Name: Miss PARI PARI
Age/Sex: 3 years 2 mons 12 days / Female
Ward Name: 1B
Address: AWATHAI GAZIPUR, UTTAR PRADESH, INDIA
Mobile No: 8417932632
Date of Admission: 19/02/2019 11:24:50 AM
Date of Discharge: 22/02/2019 07:32:00 AM

Cr No: R-007477-19
Department: R. P. Centre (Eye Centre)
Unit: Unit-V
Bed No.: 147

Drug Allergy, if any :- []

ICD Code: ^C69.6
ICD Description: Malignant neoplasm Orbit

Diagnosis

RE GROUP E RB
LE GROUP C RB

Investigation

Systemic NO KNOWN SI

Ocular

VA-UNCOOPERATIVE
RE-DOES NOT FOLLOW LIGHT
LE-FOLLOWS OBJECTS

Treatment/Operative Procedure

Surgeon DR RACHNA MEEL
Date 21/02/2019

Surgery

RE ENUCLEATION (MYOCONJUNCTIVAL TECHNIQUE) WITH
PRIMARY IMPLANT (20MM SILICON IMPLANT) WITH
CONFORMER WITH TEMPORARY TARSORRHAPHY
LE INTRAVITREAL MELPHALAN 20ug/0.1ML UNDER GA

INTRAOP- RE CORNEAL INVOLVEMENT NOTED
NO SPILLAGE NOTED
NO OPTIC NERVE INVOLVEMENT GROSSLY
NO SCLERAL EXTENSION OR CORNEAL PERFORATION NOTED

Condition at Discharge

Vision
Anterior Seg.

LE
RE-

Follows objects
lid edema ⊕
Tarsorrhaphy sutures ⊕
② - cornea clear
AC formed
lens - Transparent

IOP
Posterior Seg.

LE-
LE-

② ⊕
② ⊕
② ⊕

Advice During Discharge

Oral

SYP IBUGESIC 1 ML TDS X 5 DAYS
SYP DIGENE 1 ML BD X 5 DAYS
SYP AUGMENTIN 2.5ML TDS X 5 DAYS
WITH DR RACHNA MEEL ON TUES/FRI AFTER 1 WEEK IN OPD
NO 33 AT 9 AM
F/U IN IRCH

Follow Up

Topical

Position

BE-
E/D VIGAMOX QID X 10 days
E/D REFRESH TEARS 6T/D
RE-
E/OINT OCCUPOL TDS AND HS
3/03

22/2/19 kindly accommodate
in Dharamshala

4c HPE report after 1 week
from the floor pathology

Prepared By: Dr. SOHINI RFC

Signature Of Senior Resident

SR.V

Date & Time

The (R) subretinal fluid & visualized vitreous shows altered signal, appearing mildly hyperintense on T2 and hyperintense on T1, s/o proteinaceous/hingic nature.
B/L optic nerves are normal.

CSF - No e/o cancer
21/12/18
22/883

PET scan - No e/o osteoblastic distant skeletal metastasis
99mTc - MDP
MDP-30-14971-19

EUA -
24/12/18
B/L Rb.
(R) ? Extracocular Rb
? group ERb
(L) (L) Rb
(L) Rb



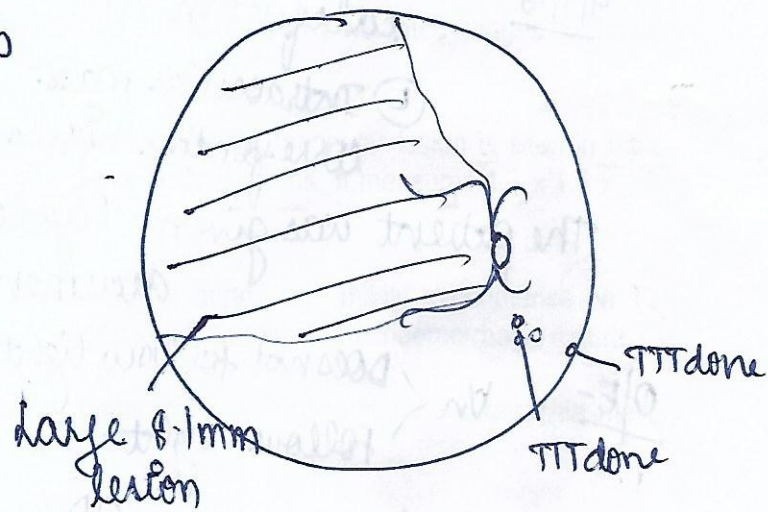

11/2/19
(R) Group E Rb.
(L) Group D Rb.

• VS progression ↑ after 2 cycles
• Retinal tumour ↓↓



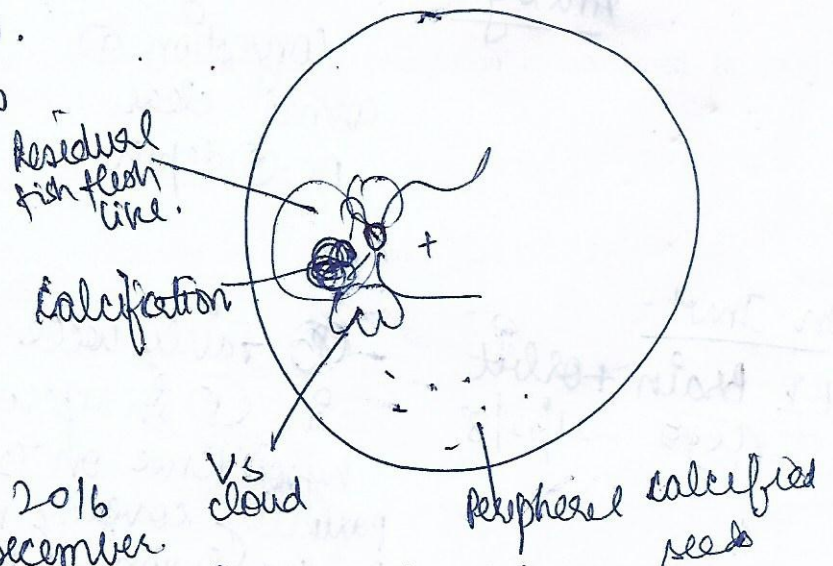

Chemotherapy - 1 cycle in 2016 December

in 2019 - 1st - 10/1/19 → 21g Etoposide (20mg), 21g Vincristine (0.6mg)
2nd - 20/1/19 → 21g Carboplatin (210mg), 21g Etoposide (20mg)

DR. RAJENDRA PRASAD CENTRE FOR OPHTHALMIC SCIENCES	
UHID: 102199064	Date: 19/02/2019 11:24:50 AM
CR No.: R-007477-19	Ward Name: 1B Bed No: 147
Name: MISS PARI PARI	Unit In-charge: Dr. Pradeep Sharma
Age: 3 Y 2 M 10 D F	Unit-V
D/O RAJESH KUMAR	ACCOUNTS- RS. 21-109895/201819 105
Address: AWATHAI GAZIPUR UTTAR PRADESH	

Informant -
Parents.

fo whitish pupillary reflex in (RE) x 2 years
whitish pupillary reflex in (LE) x 3 months.

Sudden onset

The child was brought to RPC in 2016 when she was diagnosed as (RE) retinoblastoma

USG (RE) - (R) Intraocular mass filling vitreous cavity - bright echoes with high amp. spike persisting at 60 db fo calcification
9/9/16

(L) Intraocular mass 12.3 x 6.7 mm with bright echoes & corresponding high amp. fo calcification

The patient was given 1 cycle of chemotherapy in 2016 -> no documents available.

O/E - Vn < Does not follow light
follows light

Ant seg - OD
congestion ⊕
cornea clear
AC - ⊕ depth

OS
cornea clear
AC - ⊕ depth
pupils - Df

On Imvt -
MRI Brain + orbit
(CE) - 21/12/18

⊕ fairly well defined lesion - 1.5 x 1.2 x 1.3 cm
in (LE) in superomedial quadrant, heterogeneous hypointense on T2 and isointense on T1, partially covering medial aspect of (O) optic nerve
similar lesion in (RE) with tip at optic nerve head and anteriorly reaching till ciliary body & lens - 1.2 x 1.6 x 1.6 cm. No fo extraocular extension.

ब० रो० वि० कार्ड
O.P.D. Card



नेत्र अमूल्य उपहार है
जो आप ही दे सकते हैं

अनुभाग व दिन
Section and Day
मंगलवार व शुक्रवार
Tuesday & Friday

V

कमरा नंबर
Cabin No.

डा० राजेन्द्र प्रसाद नेत्र विज्ञान केन्द्र,

अ० भा० आयु० सं०, नई दिल्ली - ११००२९

Dr. Rajendra Prasad Centre for Ophthalmic Sciences

A.I.I.M.S., New Delhi-110029

यू एच आई डी संख्या

UHID No.

आचार्य प्रदीप शर्मा का एकक

Prof Pradeep Sharma's Unit

रोगी का नाम Name of the patient	पुत्र/पुत्री/पत्नी S/D/W	लिंग Sex	आयु Age	पता Address
Pari ^o				

दिनांक DATE	निदान DIAGNOSIS	(L) Grp D .	(R) Grp E
----------------	--------------------	-------------	-----------

उपचार Treatment

11/21/2019

2 cycles

2nd # 2/02

3rd IF 23/02

5.6 - 5.9 mm

(H)

Archeal
fish
Calapicate

N-S
cloud

peripheral Calypted seeds

v.s progression ↑
after cycle

Reptual June 16

plan

some
iv. Melpalau

कृपया इस कार्ड को सुरक्षित रखें तथा अस्पताल में दिखाने के समय हर वक्त साथ लायें।

Kindly keep this Card safely and bring it on your follow-up visits.

१. धूम्रपान निषेध २. कूड़ा कर्कट केवल कूड़ेदान में ही डालें ३. थूकिये नहीं

19/02/19 Not holiday

रजिस्ट्रार कार्ड

Dr. Prasad Centre for Ophthalmic Sciences

UHID: 102199064
Dept. No.: 20160050114688
PARI
D/O: RAJESH KUMAR

9MF

Date: 10/09/2016

General
₹0

RPC OPD-Dr. Bhavna
Chawla

Unit-VI

WED, SAT

Room No.: 30

Address: AWATHAI GAZIPUR, UTTAR PRADESH, INDIA
Mobile: 8417932632



RI Head & Orbit
suppressed & contrast
enhanced 2mm cuts. Axial
coronal sagittal section through
optic nerve & pupal glo.

अनुभव
रजिस्ट्रार

वार व शनिवार
Tuesday & Saturday

इन का एकक
Fandon's Unit

Name of the patient

S/D/V

आयु
Age

पता
Address

दिनांक
DATE

निदान
DIAGNOSIS

उपचार Treatment

10 SEP 2016

Bilateral RR

① > ②

Ref

Refd to Dr. Rakesh Seth

for Paed Ophthalmology, #7

Wed/Sat

MR I orbit & brain w/ FL & CE

Accommodation
in Rameshwar

Review in Mar #NRC #53

Registration & RP clinic

① Chawal

कृपया इस कार्ड को सुरक्षित रखें तथा अस्पताल में दिखाने के समय हर वक्त साथ लायें।

Kindly keep this Card safely and bring it on your follow-up visits.

१. धूम्रपान निषेध २. कूड़ा कर्कट केवल कूड़ेदान में ही डालें ३. थूकिये नहीं



सरीरमाद्यं खलु धर्मसाधनम्

अ० भा० आ० सं० अस्पताल/A.I.I.M.S. HOSPITAL बहिरंग रोगी विभाग /Out Patient Department

अस्पताल के अन्दर धूम्रपान मना है।/SMOKING IS PROHIBITED IN HOSPITAL PREMISES

OPR-6

एकक/Unit _____

विभाग/Dept. _____

ब० रोगी० पंजीकृत सं०/O.P.D. Regn. No. _____

नाम/Name	पिता/पुत्र/पत्नी/पुत्री F/S/W/D of	लिंग Sex	आयु Age	पता/Address

निदान/Diagnosis

दिनांक/Date	उपचार/Treatment
18/05/19	Respected Dr Rachna (Ophthal) Kindly clarify whether you intend to give <u>intra-arterial</u> chemotherapy (as on your OPD card <u>intra-vitreal</u> chemo is mentioned). If child needs <u>intra-arterial</u> chemotherapy, please provide the tentative date, so we may arrange for funds. Thank you Puneet OM Peds Onco Dr Rachna Seth, Head, Division of Peds Onco

CLEAN AND GREEN AIIMS / एम्स का यही संकल्प, स्वच्छता से काया कल्प

अंगदान-जीवन का बहुमूल्य उपहार/ORGAN DONATION - A GIFT OF LIFE

O.R.B.O., AIIMS, 26588360, 26593444, www.orbo.org Helpline - 1060 (24 hrs service)

Dept of Peds



डा. बी. आर. अम्बेडकर संस्थान रोटरी कैंसर अस्पताल
Dr. B.R. Ambedkar Institute Rotary Cancer Hospital

/ A.I.I.M.S. HOSPITAL
Out Patient Department
NO PROHIBITED IN HOSPITAL PREMISES

ब०रो०वि० पंजीकृत सं०/O.P.D. Regn. No.

प्री f	लिंग Sex	आयु Age	जन्म तिथि/Date of Birth

RCH 221883

DR. B.R.A. IRCH, AHMS, NEW DELHI

RCH No. 221883

Reg. Date-20/12/2018

Clinic Ophthalmic Tumour Clinic

Clinic No. 919/2018

Deptt. MEDICAL ONCOLOGY
General



Name PARI

UHID-102199064

O/O- RAJESH KUMAR

Sex/Age F/3Y

Phone No. 8417932632

Room 5 (Shift Morning)

Address AWATHAI GAZIPUR, UTTAR PRADESH, INDIA

DR. B.R.A. IRCH AHMS NEW DELHI

दिनांक/Date

उपचार/Treatment

CH1 VCE

Day emet 4 mg IV
Day dera 4 mg IV

Day VCR 0.6 mg slow IVP

Day carboplatin 220mg in 100 ml Dextrose over 1 hr

Day Etoposide 60mg D₁ in 100 ml Dextrose over 1 hr
60mg D₂

part chemo

T. emet 4 mg 1-0-0

T. Dera 4 mg 1-0-0

Revised syp crenaffin stop (if constipation)
FU on 24/1/19 CBC/KFT/LFT

Revised in case of fever Room 12/emergency

अंगदान-जीवन का बहुमूल्य उपहार/ORGAN DONATION - A GIFT OF LIFE

O.R.B.O., AIIMS, 26588360, 26593444, www.orbo.org Helpline - 1060 (24 hrs service)

बाहर से आने वाले रोगियों के लिए धर्मशाला की सुविधा उपलब्ध है/Dharamshala facility is available for outstation patients



शरीरमाद्यं खलुधर्मसाधनम्

डा. बी. आर. अम्बेडकर संस्थान रोटरी कैंसर अस्पताल
Dr. B R A Ambekar Rotary Cancer Hospital

DR. B.R.A. IRCH, AIIMS, NEW DELHI

IRCH No. 221883

Reg. Date-20/12/2018

Clinic Ophthalmic Tumour Clinic

Clinic No. 919/2018

Deptt. MEDICAL ONCOLOGY
General



ent
AL PREMISES

OPR-6

एकक/Unit Dr SB

Name PARI

UHID-102199064

विभाग/Dept. Dr DP

D/O- RAJESH KUMAR

Sex/Age F/3Y

Phone No. 8417932632

Room 5 (Shift Morning)

D. Regn. No. _____

नाम/Name

Address AWATHAI GAZIPUR, UTTAR PRADESH, INDIA

जन्म तिथि/Date of Birth _____

निदान/Diagnosis

B/E Retinoblastoma

दिनांक/Date

उपचार/Treatment

As

*EUA of both eyes from RPC on dated.

*MRI Head 2 orbits from outside

follow up in RPC

photocopy of all document

OPD on 26/12/18 CBC / RFT / LFT

contd.

26/12/18

CSF Cytology

BMA + Bx

Room no. 15

Bone Scan, →

CBC LFT RFT

DIRC

F/U 9/1/19

Review

Retinoblastoma protocol

अंगदान-जीवन का बहुमूल्य उपहार/ORGAN DONATION - A GIFT OF LIFE

O.R.B.O., AIIMS, 26588360, 26593444, www.orbo.org Helpline - 1060 (24 hrs service)

बाहरी से आने वाले रोगियों के लिए धर्मशाला की सुविधा उपलब्ध है/Dharamshala facility is available for outstation patients

दिनांक
Date

R-18 (3)

24/10/19

C/S by SR NR

IAM:- Attempted on 25/9/19 but ophthalmic artery could not be selectively cannulated
Procedure abandoned

Plan:- Re attempt IAM

Provisional date:- ~~3/11/19~~ 15/11/19

~~th~~

Detailed

15/11/19

C/S/B SEMR

Noted
family may
confirm 2 days
before

all set

IAM therapy could not be done
as an emergency can was taken up

Provisionally posted for 20/11/19

Please admit the patient and inform
one day prior.

Ango
SEMR

ALL INDIA INSTITUTE OF MEDICAL SCIENCES

DEPARTMENT OF PAEDIATRICS

UNIT III - DISCHARGE SUMMARY



सरीरमात्रं खलु धर्मसाधनम्

NAME: PARI	AGE: 3y 11 m	SEX: Female	UHID No: 102199064
DATE OF ADMISSION: 15/11/19	DATE OF DISCHARGE: 16/11/19	Bed: C6/34	
DIAGNOSIS: B/L Retinoblastoma- Right eye enucleated group E, Left group D. Admitted for IAM			
Consultants In charge: Prof S K Kabra, Prof R Seth, Dr K R Jat, Dr JP Meena, Dr Aditya K Gupta			
Address: Awathai Gazipur, UP India			

HOSPITAL COURSE: Child is a diagnosed case of bilateral RB, admitted for intra arterial melphalan.

Child was admitted for the same; however procedure was cancelled as emergency case was taken up in the slot. Procedure has been tentatively rescheduled for 20/11/19.

INVESTIGATIONS: Not done

CONDITION AT DISCHARGE:

Conscious, oriented, afebrile.

Weight- 15 kg

HR-100/min, good volume pulse, CFT<3 sec, BP -98/54mm Hg; RR-24/min, SpO2 99% room air

No pallor, no cyanosis, no clubbing, no icterus, no lymphadenopathy or pedal edema.

Chest: B/L air entry equal, no wheeze/crepts; CVS: S1 S2 normal, no S3 or murmurs

P/A: Soft, non tender, no hepatomegaly, no splenomegaly. No free fluid. BS +

CNS: Conscious, no cranial nerve deficit, no focal neurological deficit, no meningeal signs.

ADVICE AT DISCHARGE:

~~Continue on melphalan~~

Senior Resident

Dr Richa

Junior Resident

Dr Kritika

Rescheduled
for 20th
To admit on 19th.



डा. बी. आर. अम्बेडकर संस्थान रोटरी कैंसर अस्पताल
Dr. B.R. Ambedkar Institute Rotary Cancer Hospital

अ.भा.:

DR. B.R.A. IRCH, AIIMS, NEW DELHI

205

OPR-6

बि
अस्पताल के 3

IRCH No. 221883

Clinic Ophthalmic Tumour Clinic

Deptt. MEDICAL ONCOLOGY
General

Name PARI

नाम

D/O- RAJESH KUMAR

Phone No. 8417932632

Address AWATHAI GAZIPUR, UTTAR PRADESH, INDIA

Reg. Date-20/12/2018

Clinic No. 919/2018 No. 919/2018



UHID-102199164 D-102199064

Sex/Age F 3Y. ex/Age F 3Y

Room 5 (Shift Morning) Shift Morning

e of Birth

एकक/Unit

DRSB/OP

विभाग/Dept.

Med Onc

नाम/Name

निदान/Diagnosis

B/L R.B.

दिनांक/Date

17/10/19

उपचार/Treatment

Adv! - C#4 VCR-Topotecan

① 2mg Emeset 4mg i.v.p. D1, D2

② 1mg VCR 1mg i.v.p. D1

③ 1mg Topotecan

D1 - 4mg / 1/2 NS / i.v.

D2 - 1.7mg

④ Symp. Looz 2tsf X 4 days

⑤ T Emeset 4mg 208

⑥ 1mg GCSF 75ug s.c. OD X 5d

(R.No. 15) D1 L D2 D3 D4 D5 onward
27/10/19 28/10 29/10 30/10 31/10

- R.T Registration for ERAT

- F/U on 14/11/19 c CBC (LFT)

Day Care



14

अंगदान-जीवन का बहुमूल्य उपहार/ORGAN DONATION - A GIFT OF LIFE

O.R.B.O., AIIMS, 26588360, 26593444, www.orbo.org Helpline - 1060 (24 hrs service)

बाहर से आने वाले रोगियों के लिए धर्मशाला की सुविधा उपलब्ध है/Dharamshala facility is available for outstation patients



Dr. B. R. AMBEDKAR INSTITUTE ROTARY CANCER
ALL INDIA INSTITUTE OF MEDICAL SCIENCES NEW DELHI

DISCHARGE SLIP

Indoor Reg No 221883 IRCH NO 221883 Ward DAYCARE

Consultant Name DR. LALIT KUMAR

Patient Name Miss PARI PARI Age 3 Sex Female

Admission For CHEMOTHERAPY Admission Date 24/10/2019 Discharged Date 24/10/2019

Diagnosis

Chemo. Protocol:

Cycle/Day: C4D2

Drugs Administered

PREMEDICATION GIVEN

Inj Ondansetron 4 mg IVP

CHEMOTHERAPY/IMMUNOTHERAPY GIVEN

Drug Name	Final Dose	Unit	Soln.	Infusion
inj Topotecan	1.7 mg	250 m	NS	30 mins

Advice Attend OPD for follow up assessment

Re-appointment in on 24/10/2019

Signature of Physician
dr sindhu



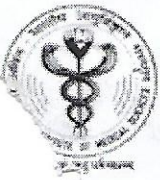

Dr. B. R. AMBEDKAR INSTITUTE ROTARY CANCER
ALL INDIA INSTITUTE OF MEDICAL SCIENCES NEW DELHI

202

DISCHARGE SLIP

Indoor Reg No 221883 IRCH NO 221883 Ward DAYCARE

Consultant Name DR. LALIT KUMAR

Patient Name Miss PARI PARI Age 3 Sex Female

Admission For CHEMOTHERAPY

Admission Date 23/10/2019

Discharged Date 23/10/2019

Diagnosis

Chemo. Protocol:

Cycle/Day: C4D1

Drugs Administered

PREMEDICATION GIVEN

Inj Ondansetron 4 mg IVP

CHEMOTHERAPY/IMMUNOTHERAPY GIVEN

Drug Name	Final Dose	Unit	Soln.	Infusion Time
inj Topotecan	1.7 mg 4 mg	250 m	NS	30 mins
Inj Vincristine	1 mg	IVP		
inj Topotecan	1.7 mg	250 m	NS	30 mins
Inj Vincristine	1 mg	IVP		

Advice

Re-appointment in on 23/10/2019

Signature of Physician
Dr kapil Goyal

R.No.-19-Cardi lab.

हृदय वक्ष एवं तंत्रिका विज्ञान केन्द्र

ब० रो० वि०

अ० भा० आ० सं०, नई दिल्ली - 110029

Cardiothoracic & Neurosciences Centre, O.P.D.

A.I.I.M.S., New Delhi-110029

दिनांक

Date

विभाग

Deptt.

ब०रो०वि०सं०

O.P.D. No.

INRC 304/2019

UHID: 102199064

Neuroimaging and

Interventional

Neuroradiology-I

INRC

Date 05/09/2019

THU

Gen

3Y 8M 27D

/Female

Name PARI

D/O RAJESH KUMAR

Phone No. 8417932632

Consultant Room 18

Dr. LEVI JOSEPH



Diagnosis

05/09/19.

CL/IS SRNR.

Case Referred from RPC (Prof Radhika Tondani unit)
Dr. Rachna to Dr. Joseph Sir.

Case of B/L Retinoblastoma, Right eye enucleation (Allms)

on 20.02.2019

LE - 6/15 (L) eye - intravitreal melphalan on 21.02.2019.

8 times chemo.
cycle-05/07/19.

Now came for intra arterial melphalan therapy
outside MRI (02/05/19): - Partial calcified lesion in (L) globe (2-3x4mm)

Referred for intra arterial melphalan therapy.

Plan:

Date for embolization

Seen
all the
14.09.2019

Provisionally posted on 12.09.2019.



डा. बी. आर. अम्बेडकर संस्थान रोटरी कैंसर अस्पताल
Rotary Cancer Hospital
A.I.I.M.S. HOSPITAL

5-11
28/11
OPR-6

Patient Department
PROHIBITED IN HOSPITAL PREMISES

DR. B.R.A. IRCH, AIIMS, NEW DELHI

IRCH No. 221883

Clinic Ophthalmic Tumour Clinic

Deptt. MEDICAL ONCOLOGY
General

Name PARI



D/O- RAJESH KUMAR

Phone No. 8417932632

Reg. Date-20/12/20

Clinic No. 919/20

RT-109502



ब०रो०वि० पंजीकृत सं०/O.P.D. Regn. No.

UHID-1021990

लिंग
Sex

आयु
Age

जन्म तिथि/Date of Birth

Sex/Age F /

Room 5 (Shift Morn)

निदान/Diagnosis

B/L RB

दिनांक/Date

उपचार/Treatment

27/12/19

C/S/I RT OPD → Prof S. Pathy

Adv- Review in RT OPD on 3/1/19 for final plan

5/50
3/1

10/10

3/1/20

C/D/W Prof S. Pathy

B/L RB, Post chemotherapy (last in Oct, 19)

VISION- Counting fingers

- Father explained about disease status & poor chances of vision preservation
- To discuss with Ophthalmology regarding Management of RD

Review on 7/1/20
in RT-OPD
→ Prof. S. Pathy

10/10

अंगदान-जीवन का बहुमूल्य उपहार/ORGAN DONATION - A GIFT OF LIFE

O.R.B.O., AIIMS, 26588360, 26593444, www.orbo.org Helpline - 1060 (24 hrs service)

ब० रोगी वि० कार्ड
O.P.D. Card

डा० राजेन्द्र प्रसाद नेत्र विज्ञान केन्द्र,
अ० भा० आयु० सं०, नई दिल्ली - ११००२९
Dr. Rajendra Prasad Centre for Ophthalmic Sciences
A.I.I.M.S., New Delhi-110029



नेत्र अमृत्य उपहार है
जो आप ही दे सकते हैं

अनुभाग व दिन
Section and Day
मंगलवार व शुक्रवार
Tuesday & Friday

V

कमरा नंबर
Cabin No.

यु एच आई डी संख्या
UHID No.

102 / 99064

आचार्य प्रदीप शर्मा का एकक
Prof. Pradeep Sharma's Unit

रोगी का नाम Name of the patient	पुत्र/पुत्री/पत्नी S/D/W	लिंग Sex	आयु Age	पता Address
Paeu		F	3y	

दिनांक DATE	निदान DIAGNOSIS
	Stable disease + diffuse RD

उपचार Treatment

EUA done ↓ unit V by Dr. Sujeta /
Dr. Rachna Mehl

9/12/19

LAST EUA

(22/11/19)

(R) Enucleated
for Group E
RB (21/2/19)

(L) Partially
enucleated
Group D RB

HPE: (R) Poorly diff

RB, choroid & ON

few of tumor
9 cycles of CT

Failed
2 cycles
of IACT

(R) Enucleated
(Exophthalmos)
PR RB c 30% Calcification



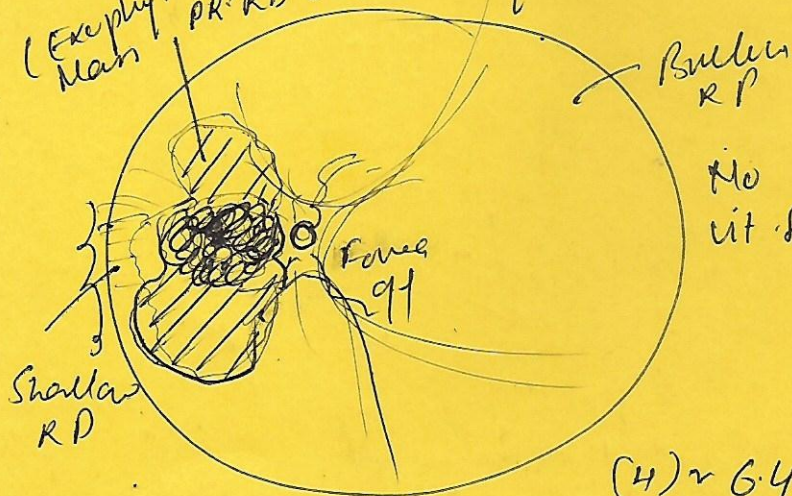

कृपया इस कार्ड को सुरक्षित रखें तथा अस्पताल में दिखाने के समय हर वक्त साथ लायें।

Kindly keep this Card safely and bring it on your follow-up visits.

१. धूम्रपान निषेध २. कूड़ा कर्कट केवल कूड़ेदान में ही डालें ३. थूकिये नहीं

दिनांक - Date

उपचार- Treatment

Father explained risk of
extraocular extension / Poor vis. Prog.
→ Adv enuc / Va - HMCB
/ ~~Father~~ / Father
does not
want -
enucleation
child manoeuvres
around
unaided
as reported
by father

Adv EBRT (JAC tried
twice &
failed)

↓
To show
Dr Sushmita

Adams 7w/1Fm

② E/d mycin TDS 000 x 5 days

नेत्र ईश्वरीय सर्वश्रेष्ठ उपहार है जिनका मनुष्य जीवन में दान करना परमश्रेष्ठ है।

इनकी पूर्ण रक्षा कीजिए ताकि ये आपकी रक्षा कर सकें।

Eyes are God's most precious gift to man kind. Take full care of them

So that they can take care of you

ब० रो० वि० कार्ड
O.P.D. Card

डा० राजेन्द्र प्रसाद नेत्र विज्ञान केन्द्र,
अ० भा० आयु० सं०, नई दिल्ली - ११००२९
Dr. Rajendra Prasad Centre for Ophthalmic Sciences
A.I.I.M.S., New Delhi-110029



अनुभाग व दिन
Section and Day
मंगलवार व शुक्रवार
Tuesday & Friday

V

कमरा नंबर
Cabin No.

यु एच आई डी संख्या
UHID No. 102199664

आचार्य प्रदीप शर्मा का एकक
Prof. Pradeep Sharma's Unit

रोगी का नाम Name of the patient	पुत्र/पुत्री/पत्नी S/D/W	लिंग Sex	आयु Age	पता Address
Purvi Pargam		F	37	
दिनांक DATE	निदान DIAGNOSIS			
	उपचार Treatment			
	R.T. myopia ECR No. 111000 19.12.2019 II 63. 8:30 AM N.P.O 2:00 PM Dr. Sumit Bhatia R.B. I.P.M. - O.P.D. 20-22-11-21 medication to Tablet Ten... least comes to 100mm B.E. & Comm. 24/11/2019			

कृपया इस कार्ड को सुरक्षित रखें तथा अस्पताल में दिखाने के समय हर वक्त साथ लायें।

Kindly keep this Card safely and bring it on your follow-up visits.

१. धूम्रपान निषेध २. कूड़ा कर्कट केवल कूड़ेदान में ही डालें ३. थूकिये नहीं

दिनांक - Date 27/12/2019

उपचार- Treatment

Pinned Punct 00



नेत्र ईश्वरीय सर्वश्रेष्ठ उपहार है जिनका मनुष्य जीवन में दान करना परमश्रेष्ठ है।

इनकी पूर्ण रक्षा कीजिए ताकि ये आपकी रक्षा कर सकें।

Eyes are God's most precious gift to man kind. Take full care of them

So that they can take care of you



शरीरमाद्यं खलु धर्मसाधनम्

एकक/Unit

विभाग/Dept.

नाम/Name

DR. B.R.A. IRCH, AIIMS, NEW DELHI

अ. IRCH No. 221883

Clinic Ophthalmic Tumour Clinic

Deptt. MEDICAL ONCOLOGY

General

Name

नाम PARI

D/O- RAJESH KUMAR

Phone No. 8417932632

Address AWATHAI GAZIPUR, UTTAR PRADESH, INDIA

Reg. Date-20/12/2018

Clinic No. 919/2018



UHID-102199064

Sex/Age F/4Y

Room 5 (Shift Morning)

HOSPITAL
Department
ITAL PREMISES

OPR-6

I.P.D. Regn. No. RT-109502

पता/Address

PARI

F

4

102190064

निदान/Diagnosis

B/L RB.

दिनांक/Date

उपचार/Treatment

22/1/2020

1604/8#5

→ Symp. A-Z 1 tsp. BD.

→ Symp. Vitofo 1 tsp. BD.

→ R/A 1 NR C CBC

[Signature]
3/1/20

29/1/20

2604/13#

CBC - CONCL

Adv.

- Cont LT.

- Refresh eye drops 2-2-2-2

- Weekly review = fresh CR report

[Signature]

5/2/2020

Child reports.

Took 366y/18#

Calculating RT.

Adv ① Cont. RT. Adv

② Refresh eye drops. ^{PR/RT} 2°-2°-2°-2°.

22/2/2020

① Eld Refresh tears Eld

Eld FML-1 ③ $\xrightarrow{1st}$ ② $\xrightarrow{2nd}$ ① $\xrightarrow{3rd}$ stop

Adv



डा. बी. आर. अम्बेडकर संस्थान रोटरी कैंसर अस्पताल
Dr. B.R. Ambedkar Institute Rotary Cancer Hospital
/ A.I.I.M.S. HOSPITAL

OPR-6

DR. B.R.A. IRCH, AIIMS, NEW DELHI

IRCH No. 221883

Clinic Ophthalmic Tumour Clinic

Deptt. MEDICAL ONCOLOGY

General

Name PARI

नाम

D/O- RAJESH KUMAR

Phone No. 8417932632

Address AWATHAI GAZIPUR, UTTAR PRADESH, INDIA

Reg. Date-20/12/2018

Clinic No. 919/2018



UHID-102199064

(RT=109502)

Sex/Age F/4Y

Room 5 (Shift Morning)

at Patient Department
IG PROHIBITED IN HOSPITAL PREMISES

ब०रो०वि० पंजीकृत सं०/O.P.D. Regn. No.

लिंग
Sex

आयु
Age

जन्म तिथि/Date of Birth

निदान/Diagnosis

B/L Retinoblastoma

दिनांक/Date

उपचार/Treatment

7/2/20

Radiation Completion Summary

Patient completed EBRT [40 Gy/20#/4 wks] to (L) orbit
by AP & left lateral orbital fields in Co⁶⁰ (E-I)
wef 13/1/20 - 7/2/20.

Tolerated RT well.

O/E.

Grade I chemodactin

Adv-

1. RIV in RPC after 3 wks. (28/2/20)

Summary (7/2/20)



लेख आरक्षण फार्म जारी तिथि.....
Riv. Completion Issue Dt.....
24/2/2020 दिल्ली-29
Dr. B.R.A. IRCH, AIIMS, New Delhi-29

(Tick)

अंगदान-जीवन का बहुमूल्य उपहार/ORGAN DONATION - A GIFT OF LIFE

O.R.B.O., AIIMS, 26588360, 26593444, www.orbo.org Helpline - 1060 (24 hrs service)

बाहर से आने वाले रोगियों के लिए धर्मशाला की सुविधा उपलब्ध है/Dharamshala facility is available for outstation patients

ब० रो० वि० कार्ड
O.P.D. Card

डा० राजेन्द्र प्रसाद नेत्र विज्ञान केन्द्र,
अ० भा० आयु० सं०, नई दिल्ली - ११००२९
Dr. Rajendra Prasad Centre for Ophthalmic Sciences
A.I.I.M.S., New Delhi-110029



नेत्र अणुच्य उपहार है
जो आप ही दे सकते हैं

अनुभाग व दिन
Section and Day
मंगलवार व शुक्रवार
Tuesday & Friday

V

कमरा नंबर
Cabin No.

यु एच आई डी संख्या

UHID No. 202109064

आचार्य प्रदीप शर्मा का एकक

Prof. Pradeep Sharma's Unit

रोगी का नाम Name of the patient	पुत्र/पुत्री/पत्नी S/D/W	लिंग Sex	आयु Age	पता Address
पति		♂	F	Ph 8417932632

दिनांक DATE	निदान DIAGNOSIS
3/8/20	उपचार Treatment Asis: (R) enucleated EB
lost EUA 3/12/19	(L) total cataract i partially regressed group ORB
(R) enucleated	
9 cycles of CT lost M 24/10/19	Adv
20 cycles of EBRT lost M 19/2/2020	To plan for cataract surgery post 6 months radiotherapy Dr. Damin pls. help (September)

कृपया इस कार्ड को सुरक्षित रखें तथा अस्पताल में दिखाने के समय हर वक्त साथ लाएं

Kindly keep this Card safely and bring it on your follow-up visits.

१. धूम्रपान निषेध २. कूड़ा कर्कट केवल कूड़ेदान में ही डालें ३. थूकिये नहीं

अ० भा० आ० वि० सं० अस्पताल
A.I.I.M.S. HOSPITAL

PRESCRIPTION SLIP

Name :- Rajesh
Rx. 324/m

UHID No. 09/09/20
O.P.D./Ward 9:20am

Attendant of Pari Sy/F
can of RPC
No fever/cough/SOB
no contact history
P.R - 65
B.P - 145/92
SpO2 - 100
T - 97.6°
R.R - 18/m

Dr. R. Anil dubyadab

Investigations

Hb	ESR	TLC/DLC	B.Urea	S. Cr.	Na/K	Ca
B. Sugar F.	PP	R	T.P/A/G	OT/PT	TFT	
X-Ray Chest	]		ECG			
ECHO						
CT Brain			MRI			
Others						

Preanaesthetic Instructions :

Premedication

Drug	Dose	Route	Time
Nil			
NPO - adequate			
I/w consent taken			

Anaesthesia details : i.v - 24G secured

I - $O_2 + N_2O + \text{sevo}$

M - $O_2 + N_2O + \text{sevo}$

R - 100% $O_2 \rightarrow$ Extubated

1.5 Ambu


  Anaesthesiologist
 (Name)
 PARIMAL CHINTALA
 (JRA-1)

Dr. Shinde.
 Dr. Chauti
 Dr. Shivani

Post-op advice

- Left lateral position
- O_2 by facemask
- Monitor vitals

Inform SOS

Anaesthesia Record

Dr. Rajendra Prasad Centre for Ophthalmic Sciences
All India Institute of Medical Sciences, New Delhi-110029

Name *Pari*

Age/Sex

3y / F

Ward/Bed

S4

Ht/Wt

102199064

CR.No.

A Grade: 1 2 3 4 5 E

Diagnosis

Surgery

Ph. No.

History & current drugs

*H/o. since 2 yrs,
H/o. 9 cycles of chemo ~~for~~ last on 24/10/19, Completed 20 cycles of EBRT
(VER topo) (last on 10/2/2020)
No other co-morbidities, URI, smoking
No preinatal complications*

Immaturity / post gestational age / cyanosis / apnoea

Previous Anaesthesia Exposure & its complications:

Congenital Anomalies/Syndrome:

Airway examination: Mallampati Class

Neck movements (N) Retrognathia Nil

Nasal Patency (N) Facies (N)

Consils (N) Intubation: simple/difficult

Respiratory System: Resp. Rate 22

Auscultation- B/L VBS (+)

Cardiovascular System: Heart rate 100 bpm

Pulse rate

Nack Veins - (N)

Preordial Thrill

Heart Sounds

Murmur

Preop. SpO₂

V access: Easy

Nervous System: MR / Delayed mile stones / CP / Seizures Nil

Musculoskeletal system examination Nil

दिनांक - Date

उपचार- Treatment

C/O/W ~~Dr~~ Dr Rachna Meel

Wdr

→ Df EVA on Monday → 3/8/20

→ COVID test on → 1/8/20 @ 9am
in Ward 2A

30/07/2020

Kindly Accomodate
in Dharamshala

C.M.O.
R.P. Centre for Ophthalmic Sciences
India Institute of Medical Sciences
New Delhi-110029

See
ans

↓
3/8/2020 @ 8:30AM
in OT fifthth floor.
Monday
N/A explained - 8hr
solid
6hr liquid.

नेत्र ईश्वरीय सर्वश्रेष्ठ उपहार है जिनका मनुष्य जीवन में दान करना परमश्रेष्ठ है।
इनकी पूर्ण रक्षा कीजिए ताकि ये आपकी रक्षा कर सकें।

Eyes are God's most precious gift to man kind. Take full care of them
So that they can take care of you

ब० रो० वि० कार्ड
O.P.D. Card

डा० राजेन्द्र प्रसाद नेत्र विज्ञान केन्द्र,
अ० भा० आयु० सं०, नई दिल्ली - ११००२९
Dr. Rajendra Prasad Centre for Ophthalmic Sciences
A.I.I.M.S., New Delhi-110029



नेत्र अमृत्य उपहार है
जो आप ही दे सकते हैं

8412932632

अनुभाग व दिन
Section and Day
मंगलवार व शुक्रवार
Tuesday & Friday

V

कमरा नंबर
Cabin No.

यु एच आई डी संख्या

UHID No. 10 d1 99064

आचार्य प्रदीप शर्मा का एकक

Prof. Pradeep Sharma's Unit

रोगी का नाम Name of the patient	पुत्र/पुत्री/पत्नी S/D/W	लिंग Sex	आयु Age	पता Address
Pari		F	3y	

दिनांक DATE	निदान DIAGNOSIS	उपचार Treatment
	(R) enucleated (L) partially regressed.	RB

29/7/2020

Vn - H/MCF
T/F
F

completed 20 cycles of EBRT - last on 10/2/2020

completed 9 cycles of chemotherapy - last on 12/11/19 - VER 1000.

has missed EA date of 30/3/2020.

कृपया इस कार्ड को सुरक्षित रखें तथा अस्पताल में दिखाने के समय हर वक्त साथ लायें।

Kindly keep this Card safely and bring it on your follow-up visits.

१. धूम्रपान निषेध २. कूड़ा कर्कट केवल कूड़ेदान में ही डालें ३. थूकिये नहीं



डा. बी. आर. अम्बेडकर
Dr. B.R. Ambedkar

अ.भा.:

बि.

अस्पताल के 3

एक/Unit

DRSB/DP

विभाग/Dept.

Med Onco

नाम/Name

DR. B.R.A. IRCH, AIIMS, NEW DELHI

IRCH No. 221883

IRCH Clinic Ophthalmic Tumour Clinic

Clinic Deptt. MEDICAL ONCOLOGY

Deptt General

Gener Name PARI

Name

नाम D/O- RAJESH KUMAR

D/O- Phone No. 8417932632

Phone Address AWATHAI GAZIPUR, UTTAR PRADESH, INDIA

Address

Reg. Date-20/12/2018

Clinic No. 919/2018



UHID-102199064

Sex/Age F/48

Room 5 (Shift Morning)

ल
tal
5

OPR-6

2018

2018

064

3Y of Birth

ing)

27/11/19

RF 109502

निदान/Diagnosis

B/LR.B.

दिनांक/Date

17/10/19

उपचार/Treatment

Adv: - C#4 VCR-Topotecan

- ① 2mg Emeset 4mg i.v.p. D1, D2

② 1mg VCR 1mg i.v.p. D1

③ 1mg Topotecan

D1 - 4mg / 1/2 NS / i.v. 30ml
D2 - 1.7mg

④ Symp. Looz 2tsf X 4 days

⑤ T. Emeset 4mg 208

⑥ 1mg GCSF 75ug s.c. OD X 5 days
DS onwards

(R.No. 15) D1 L 27/10/19 D2 28/10 D3 29/10 D4 30/10 D5 31/10

- R.T. Registration for EBAT

- F/U on 14/11/19 c CBC / LFT / KFT

अंगदान-जीवन का बहुमूल्य उपहार/ORGAN DONATION - A GIFT OF LIFE

O.R.B.O., AIIMS, 26588360, 26593444, www.orbo.org Helpline - 1060 (24 hrs service)

14/11/19

40 ahead C FAC

- R/v c CBC on 21/11/19 Rm (5)

egashin / Dr. S. Patny

23/12/2019
counted (5)
Room (5)
9:00 AM

delv



रेलवे आरक्षण फार्म जारी तिथि 9/12/19
Rly. Concession Issue Dt.....
डॉ. बी. रा. अ. से. के. संस्थान, नई दिल्ली-29
Dr. B.R.A. IRCH, AIIMS, New Delhi-29

28/11/19

Ev on 29/11/2020

[Signature]

date

29/01/2020

f/v on 30/07/2020 CBC
reepam



रेलवे आरक्षण फार्म जारी तिथि 30/11/2020
Rly. Concession Issue Dt.....
डॉ. बी. रा. अ. से. के. संस्थान, नई दिल्ली-29
Dr. B.R.A. IRCH, AIIMS, New Delhi-29

10/8/20

30/7/20

haranishala
plead

F/u after EVA

10/8/20. CBC

KF7/UF [Signature]

10/8/20

30/7/2020

10/8/20

delv.

- To go for Cataract operation.

- To f/v - 12/10/20