

CAUSELESS HAPPINESS ORGANISATION-REGISTRATION FORM

SPONSERSHIP FORM FOR FINANCIAL ASSISTANCE FOR MEDICAL TREATMENT

PATIENT REG NO : CHO/585/

DATE : 27/06/2024

BENEFICIARY DEMOGRAPHY

PATIENT'S NAME : RISHABH GUPTA

AGE:8 MONTH

RELIGION : HINDU

GENDER : MALE ☐ FEMALE ☐ TRANSGENDER ☐



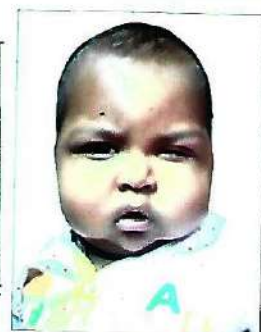

PATIENT'S FAMILY DETAIL (IN MIN 30 WORDS)

Master RISHABH is suffering with Eye Cancer Disease (RATINOBLASTOMA) and His treatment is going on AIIMS HOSPITAL. Master Rishabh's father is currently working as labour and hardly earns bread for his family. They are in very miserable situation currently, kindly help child for his chemotherapy and surgery treatment.

GUARDIAN 'S DETAIL :

FATHER'S NAME: MR SIKANDER GUPTA

MOTHER'S NAME : MRS. SONAM GUPTA

OCCUPATION: LABOUR

OCCUPATION : HOUSEWIFE

SIBLING : BROTHER ☐ SISTER ☐ TRANSGENDER ☐

FAMILY INCOME: NA

TREATMENT DETAILS:

PATIENT SUFFERING FROM : Eye Cancer Disease (RATINOBLASTOMA)

TREATMENT PRESCRIBED : CHEMOTHERAPY AND EYE SURGERY

APPROXIMATE EXPENSE FOR WHICH FINANCIAL ASSISTANCE REQUIRED: 1,50,000

TREATMENT IS DONE AT : Aiims Hospital, New Delhi

DECLARATION:

I HEREBY DECLARE THAT THE INFORMATION GIVEN ABOVE IS TRUE AND TO THE BEST OF MY KNOWLEDGE.I AM NOT IN THE FINANCIAL POSTION TO ARRANGE FUNDS REQUIRED FOR THE TREATMENT OF MY CHILD.I AM FULLY AWARE OF THE FACT THE ORGANISATION WILL BE RAISING FUND FOR THE TREATMENT OF MY CHILD AND I HAVE NO OBJECTION WITH IT.

(SIGN OF THE FATHER/GUARDIAN)



सेवा में

प्रिमान दलित मंचठप

कने काजलेश है नमंग आगि नाई आरिनाईलेशान
मो मछोदय

सकिनद निबंदन है। कि मे सोनम गुप्ता
ग्राम हाटा जिला कुशीनगर कि रहने
वाली हु मेरे बच्चे के एक आंख में
आई कैंसर कि बिमारी है मेरे बच्चे का
नाम रिषभा है जिसका इलाज दिल्ली
के एम्स आस्पिटल में चल रहा है
जिसका खर्चा डाक्टर ने 1500000
बनाया है। निसे बपुरा करने में
आसुमर्थ हु आप से निबंदन है कि
मेरे बच्चे के इलाज में हमारी मदद करे
गे सदा आपके आभारी रहूंगी।

ध्यावाद

सोनम गुप्ता
ग्राम हाटा जिला
कुशीनगर

Patient Name: MASTER RISHABH GUPTA	Center Name: A S HEALTH SQUARE
Age / Sex: 6 M / M	Referred By: AIIMS
Patient ID: 23891	Date: 27/04/2024

CEMRI BRAIN WITH ORBIT

MR IMAGING OF BILATERAL ORBITAL REGION WAS PERFORMED ON A 1.5 T MR SYSTEM USING STIR, T1W AND T2W SECTIONS IN AXIAL AND CORONAL PLANES AND CORRELATED WITH T2W SAGITTAL OBLIQUE IMAGES. ADDITIONAL, AXIAL T2 & FLAIR IMAGES OF BRAIN WERE OBTAINED. POST GAD T1 WEIGHTED FS IMAGES WERE OBTAINED IN MULTIPLE PLANES.

ORBIT:

The study reveals well defined lobulated bilateral intraocular mass lesions in posterior segment arising from retina. The lesions are involving vitreous. No extraocular extension is seen. The lesion appears hyperintense on T1W images and hypointense on T2W images with respect to vitreous. Post gadolinium lesion shows intense homogeneous enhancement. The lesion measures 1.2 x 1.8 cm on left and 0.6 x 0.6 cm on right side. There is thickening of sclera. There is associated subretinal hemorrhage.

Bilateral optic nerves show normal signal intensity and contours.

Bilateral extra-ocular muscles, intraconal and extraconal spaces show normal MR morphology with no evidence of any obvious focal signal alteration or collection apparent at present on the available MR images.

Retro-ocular space and fat planes are preserved.

Optic chiasma appears normal in contours and signal intensity. Bilateral cavernous sinuses appear normal.

BRAIN:

The study reveals no significant focal lesion in the brain. The cerebral parenchyma shows normal signal characteristics. Myelination pattern of the brain is normal.

No evidence of restricted diffusion noted. The basal ganglia, thalami and internal capsules appear normal.

The mid-brain, pons and medulla appear normal. The cerebellum appears normal.

The ventricular system appears normal. The septum is in mid line. The sulci, fissures & basal cisterns appear normal.

The pituitary gland, optic chiasm and bilateral parasellar regions appear normal.

The corpus callosum appears normal. Intracranial vascular structures in view are normal.

Health Square

Wellness / Diagnostics



Patient Name: MASTER RISHABH GUPTA	Center Name: A S HEALTH SQUARE
Age / Sex: 6 M / M	Referred By: AIIMS
Patient ID: 23891	Date: 27/04/2024

CEMRI BRAIN WITH ORBIT

MR IMAGING OF BILATERAL ORBITAL REGION WAS PERFORMED ON A 1.5 T MR SYSTEM USING STIR, T1W AND T2W SECTIONS IN AXIAL AND CORONAL PLANES AND CORRELATED WITH T2W SAGITTAL OBLIQUE IMAGES. ADDITIONAL, AXIAL T2 & FLAIR IMAGES OF BRAIN WERE OBTAINED POST GAD T1 WEIGHTED FS IMAGES WERE OBTAINED IN MULTIPLE PLANES.

Paranasal sinuses and mastoid regions in view are unremarkable. No abnormal leptomeningeal or parenchymal enhancement is seen.

IMPRESSION: MR findings reveal :

- Well defined lobulated bilateral intraocular homogeneously enhancing mass lesions in posterior segment arising from retina suggestive of retinoblastoma.
- Bilateral optic nerves are normal.

Please correlate clinically.


Dr. SANDEEP DUA
HOD Radiology
MBBS, MD

The above report is a professional opinion and needs to be correlated with clinical history and other relevant investigation for final diagnosis. If incase results are alarming or unexpected may be due to typographic errors, hence please contact within 7 days. (K)

ब० रो० वि० कार्ड
O.P.D. Card

डा० राजेन्द्र प्रसाद नेत्र विज्ञान केन्द्र
अ० भा० आयु० सं०, नई दिल्ली - 110029

Dr. Rajendra Prasad Centre for Ophthalmic Sciences
A.I.I.M.S., New Delhi-110029

यू०एच०आई०डी० संख्या
UHID No.



अनुभाग व दिन
Section and Day
मंगलवार व शुक्रवार
Tuesday & Friday

V

कमरा नंबर
Cabin No.

आचार्य एम. एस. बजाज का एकक
Prof. M. S. Bajaj's Unit

रोगी का नाम Name of the Patient	पुत्र/पुत्री/पत्नी S/D/W	लिंग Sex	आयु Age	पता Address
Rushabh Gupta				
दिनांक DATE	निदान DIAGNOSIS	उपचार Treatment		
30/4/2024	B/L Rb / (R) GpD (Drs) (C) GpE	Buphthalmic no 2N		
	CE MRI Orbit & Brain 27/4/2024 no ON. seen MRI to confirm the same (53) (11:00 AM) To continue Chem Date for EVA 10wks Rachar			

कृपया इस कार्ड को सुरक्षित रखें तथा अस्पताल में दिखाने के समय हर वक्त साथ लायें

Kindly keep this Card safely and bring it on your follow-up visits.

- धूम्रपान निषेध 1. No Smoking
- कूड़ा कर्कट केवल कूड़ेदान में ही डालें 2. Use Dustbin
- थूकिये नहीं 3. No Spitting

01/07/24
RNO-63
8/10/24

R. P. Centre (Eye Centre)

General

UHID: 107473575

Dept. No. 20240050052039

Clinic. No.: 2024/00/117

RISHABH GUPTA

S/O: SIKANDAR GUPTA

6M/M

Date: 25/04/2024

#0

Ocular oncology-D. SR

Ocular Oncology 142B.

Unit-VI

Room No.: 142

Address: VILL LAXMI PUR TOLA TEH DISTT HATE KUSHI NAGAR,
UTTAR PRADESH, INDIA

Mobile: 9956110460



19315475107

Dharmender

अनुभाग व दिन

Section and Day

मंगलवार व शुक्रवार

Tuesday & Friday

V

कमरा नंबर

Cabin No.

32

UHID No.

Prof. M. S. Bajaj's Unit

रोगी का नाम Name of the Patient	पुत्र/पुत्री/पत्नी S/D/W	लिंग Sex	आयु Age	पता Address
दिनांक DATE	निदान DIAGNOSIS	उपचार Treatment		
VA (Cordiff) (25, 76)	RG Grp D / CGrPE (Buphtthalmic) diffuse vitreous seeds	no LN		
No Lymph nodes	CEB or Pachyos in RB clous	→ CEMRI Brain & orbit.		
USG	Fast suppressed, axial, sagittal & coronal section through the optic N. (2mm section) & pineal gland	BP		
CRG	4.69 mm	LE [red] robot		

कृपया इस कार्ड को सुरक्षित रखें तथा अस्पताल में दिखाने के समय हर वक्त साथ लायें।

Kindly keep this Card safely and bring it on your follow-up visits.

- धूम्रपान निषेध
- कूड़ा कर्कट केवल कूड़ेदान में ही डालें
- शूकिये नहीं

No Smoking

2. Use Dustbin

3. No Spitting

26B
Low



**Dr. B. R. AMBEDKAR INSTITUTE ROTARY CANCER HOSPITAL
ALL INDIA INSTITUTE OF MEDICAL SCIENCES NEW DELHI**

DISCHARGE SLIP

Date: 13-06-2024

Indoor RegNo.: 0

UHID: IRCH
No.: 319018

Ward: DayCare

Consultant Name: DR. SAMEER
BAKHSHI

Patient Name: rishabh gupta

Age: 0 **Sex:** Male

Admission Date: 6/13/2024 12:00:00
AM

Chemo. Protocol: VEC in /kg D1,D2 q 4 wkly

Diagnosis: RETINOBLASTOMA **Cycle/Day:** c3 d2

DRUGS ADMINISTERED

PREMEDICATION GIVEN

Inj Ondansetron 2 mg

Inj Dexamethasone 2 mg

CHEMOTHERAPY/IMMUNOTHERAPY GIVEN

SNo.	Drug Name	Drug Other	Final Dose	Unit	Soln	Infusion
1	Inj Etoposide		40mg	100 ml	5%D	2 hrs

Advice:

Re-appointment In:

On:

Prescribed Treatment

Signature of Physician

Dr. Prasun Bhaskar



अखिल भारतीय आयुर्विज्ञान संस्थान, नई दिल्ली
ALL INDIA INSTITUTE OF MEDICAL SCIENCES, NEW DELHI
NATIONAL CANCER INSTITUTE

UHID:	107473575	Name:	Mr rishabh gupta
Age :	7 months 5 days	Sex :	Male
Reg Date :		Verification Time:	18/05/2024 02:47 pm
Ward Name:	IRCH DAY CARE 1 (IRCH BUILDING 2 F)	Lab Ref No:	1683
Unit Name :	Unit-I	Unit Incharge :	
Department :	Medical Oncology	Sample Collection Date:	18/05/2024 09:17 am
Lab Name:	NCI CORE LAB	Lab Sub Centre:	
Report Generated Date:	18/05/2024 02:47 pm	Dept / IRCH No:	319018
Recommended By:	Dr. Amlesh Seth	Sample Recieved Date:	18/05/2024 01:18 PM

Sample Details : E180524187

Report			
Test Name	Result	Comment	Normal Range
Hemoglobin	10.200 g/dL		• 13 - 17 g/dL 0Y - 100Y (M)
Hematocrit	35.313 %		• 40 - 50 % 0Y - 100Y (M)
RBC Count	4.740 10 ¹⁵ /μL		• 4.5 - 5.5 10 ¹⁵ /μL 0Y - 100Y (M)
WBC Count	18.540 10 ⁹ /μL		• 4 - 10 10 ⁹ /μL 0Y - 100Y (A)
Platelet Count	373 10 ⁹ /μL		• 150 - 400 10 ⁹ /μL 0Y - 100Y (A)
MCV	74.500 fL		• 83 - 101 fL 0Y - 100Y (A)
MCH	21.519 pg		• 27 - 32 pg 0Y - 100Y (A)
MCHC	28.8845 g/dL		• 31.5 - 34.5 g/dL 0Y - 100Y (A)
RDW	22.800 %		• 11.6 - 15 % 0Y - 100Y (A)
Neutrophils	53.700 %		• 40 - 80 % 0Y - 100Y (A)
Lymphocytes	33.800 %		• 20 - 40 % 0Y - 100Y (A)
Eosinophils	0.100 %		• 0 - 7 % 0Y - 100Y (A)
Monocytes	5.100 %		• 3 - 11 % 0Y - 100Y (A)
Basophils	0.400 %		• 0 - 2 % 0Y - 100Y (A)
Neutrophils - Abs	9.95508 10 ⁹ /μL		• 2 - 7 10 ⁹ /μL 0Y - 100Y (A)
Lymphocytes - Abs	6.26652 10 ⁹ /μL		• 1 - 3 10 ⁹ /μL 0Y - 100Y (A)
Eosinophils - Abs	0.01854 10 ⁹ /μL		• 0.02 - 0.5 10 ⁹ /μL 0Y - 100Y (A)
Monocytes - Abs	0.94554 10 ⁹ /μL		• 0.2 - 1 10 ⁹ /μL 0Y - 100Y (A)
Basophils-Abs	0.07416 10 ⁹ /μL		• 0 - 0.1 10 ⁹ /μL 0Y - 100Y (A)

Overall Comment :

Authorised Signatory

()

Verified By
(amitlabnci)



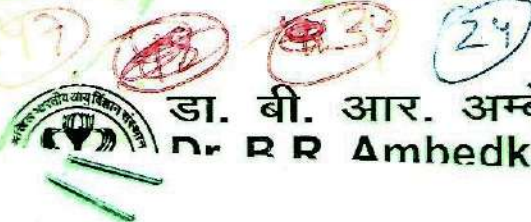

CR-88911

204

डा. बी. आर. अम्बेडकर संस्थान रोटरी कैंसर अस्पताल
Dr. B.R. Ambedkar Institute Rotary Cancer Hospital

A.I.I.M.S. HOSPITAL

OPR-6

Patient Department

3 PROHIBITED IN HOSPITAL PREMISES

DR. B.R.A. IRCILAHIMS NEW DELHI

IRCH No. 319018

Clinic Paed. Lymphoma Leukemia Clinic

Deptt. MEDICAL ONCOLOGY

(General)

नाम

Name RISHABH GUPTA

S/O- SIKANDAR GUPTA

Phone No. 9956110460

Address VILL. LAXMI PUR TOLA TEH DISTT HATE KUSHI NAGAR,
UTTAR PRADESH, INDIA

Paid Online

Reg. Date-01/05/2024

Clinic No. 2024/01958



UHD-107473575

Sex Age M 44

Room 13 (Shift Morning)

Room 13 (Shift Morning)

19018

इसरोवि० पंजीकृत सं०/O.P.D. Regn. No.

लिंग
Sexआयु
Age

जन्म तिथि/Date of Birth

6MO:

Male

निदान/Diagnosis

Adis: Bilateral Retinoblastoma, -.

दिनांक/Date

07/05

उपचार/Treatment

S/P: C1 Ex's (01/05/2024).

Adv: To take medication as per prescription.

● Next opd t/o: 08/05/2024.

Rx: Inj Magnax 300mg i.v Q12HRly.

Inj Amikacin 100mg i.v Q24HRly

Inj G.C.S.F 40mg SC Q24HRly

To cont: CH.M.W/S.I/S.B
Hecady (Hecady) (Sikand)

Syrup Sinarwest 2.5 ml 808.

Next opd t/o 08/05/2024. T.C.B.C/S.E/PFT/CT

अंगदान-जीवन का बहुमूल्य उपहार/ORGAN DONATION - A GIFT OF LIFE

O.R.B.O., AIIMS, 26588360, 26593444, www.orbo.org Helpline - 1060 (24 hrs service)

Pharmahala facility is available for outstation patients

5/5/24
 For with CB C+LFT/RFT
 ON 20/5/24

Bansal

①^{am}

5/5/24
 CBC
 RFT/LFT / ②

22/5/24
 d1

24/5/24

d2

Plan To proceed = C#2 C&U

↓
 Inj. Euset 2mg i.v. (~~कातरा-15~~)
 Inj. Dexam 1.5mg i.v.

(Day care
 New Pvt)

↓

Inj. VCR 0.4mg iv slow push - D1, (~~कातरा-15~~)

Inj. Carboplatin 150mg/100ml NS iv over 2hrs. - D1, ~~कातरा~~

Inj. Steroids 40mg/100ml 5% D₅ iv over 2hrs - D1, D2

CT - Inj. GCSF 40ug s.c. OD (D4-D9) (कातरा - 15)

Inj. Euset (2mg/5ml) 5ml TDS x 3d → तीन बार, तीन दिन तक
 Inj. Dexam 2mg 1 tab BD → एक गोली सुबह शाम तीन दिन
 Inj. Loraz JR 15mg 1/2 tab BIFOD x 3d → (आधी गोली सुबह)

OPD review ✓

10/6/24 = CBC
 RFT/LFT

Shivam Bansal
 Dr SHIVAM BANSAL
 Senior Resident
 Pediatric Oncology
 AIIMS, New Delhi

D4/D5
 27/5/24
 D2
 28/5
 D3
 29/5
 D4
 30/5/24
 D5
 31/5/24
 D6
 1/6/24



आपातकालीन नं. (Emergency No): 2024/030/0041925

दिनांक DATE: 05/05/2024

समय TIME: 11:01:25 AM

NON-MLC

नाम NAME: MR RISHABH gupta

आयु AGE: 6 months 23 days

लिंग SEX: M

S/O: SIKANDAR GUPTA

पता ADDRESS:

मकान संख्या H.NO:

VILL LAXMI PUR TOLA TEH
DISTT HATE KUSHI NAGAR

गली / सड़क STREET/ROAD

शहर/प्रान्त CITY/BLOCK:

पिन PIN:

राज्य STATE:

UTTAR PRADESH

दूरभाष सं. PHONE NO:

9956110460

मोबाइल MOBILE NO:

9956110460

स्थान Location:

Pediatrics Emergency

ब्रॉट ब्रॉट BY: Relative

Criticality: Red / Yellow / Green

Triage: Responsive/ Unresponsive HR /min BP mmHg RR /min spO2 %

Shifted to Paeds/ Main/ New Emergency

Presenting Complaints

Primary Assessment (ABCDE): Assessment Pentagon

Airway Open & stable: Yes/No If No..... Breathing: RR 40/min Efforts: Normal/Poor/increased Auscultation: Air entry: Normal/poor/Differential Added sounds: None/Stridor/Wheeze/Crackles SpO2 on Room air 100%	Circulation HR 142/min CFT 2-3"secs. BP 120/80, 130/82 (unstable) Peripheral pulse: Poor/Good Central pulse: Poor/Good Skin temp: Warm/cool Others	Disability GCS E4V4M6 imitable Pupil size 4/1.5 mm Pupillary Reactions..... Motor activity: Normal & Symmetrical/Asymmetrical/ Posturing/Flaccidity/Seizure Blood Sugar 142 mg/dl Exposure: Temp 98.1 F Colour: Normal/pallor/cyanosis/mottled Any other skin lesions.....
---	--	--

Diagnosis

Sup: Delayed Hemorrhagic cystitis

Adv: Med Enco LA on call

Adv: urinary catheterization & continuous

1/10 Med On W SR on call

IV

iv formula

• CBC

• CRAT

• VAS

• CECT

brain

1:00pm

To rule out RCP & CNS metastasis → will need CECT head

Inj 3/ saline 40ml over 30 mins flb Inj
3/ saline @ 4ml/hr to continue

IVF N/255 (100KCl) @ 13ml/hr

- Head end elevation, head in midline, minimal stimulation

6/5/24

1:00pm

✓ Inj west 4mg sc co

night

✓

Amoxicillin

245mg

und
No. 1000

Inj: Ceftriaxone 750mg IV BD

Car
10 (miles)

7:30pm

Discharge multiple times with CT SR on call.
Completed 2 emergency interventions

अखिल भारतीय आयुर्विज्ञान संस्थान, नई दिल्ली-110029
ALL INDIA INSTITUTE OF MEDICAL SCIENCES, NEW DELHI-110029

नाम
Name

Rishabh

उम्र
Age

सर्विस
Service

दिनांक
Date

यू.एच.आई.डी. नं.
UHID No.

प्रोफेसर इंचार्ज
Professor I/C

एपिस्टा:-

107473575

6 month R/M

Dr Niranjan B

Notes written by

06/05/2024 :-

CLINICAL NOTES

P.R :- 140/min :-

C/L :- Leukopeny

C.R.T :- 3-4 Sec :-

↓ ↓ ↓ Puffy tumours

B.P :- $\frac{130}{80}$ mm Hg

:- 2 days :-

SpO₂ :- 99% @ R.A

O/E :- P-I-C-L-Y-K-E-

Available Ix :-

Hmg (05/05/24) :-

9.9 $\frac{20,880}{16,770}$ < 4.93 lph :-

C.I.R.P/A

Impression :-

B/L Retinoblastoma.

S/P: C₁ EV (1/05/24)

Seizis ??

Plan :-

IVF DNS (1:100) @ 30ml/hr :-

W/H by Dr. Sheeshank
Continue